





Giant Cell Epulis

Pearls

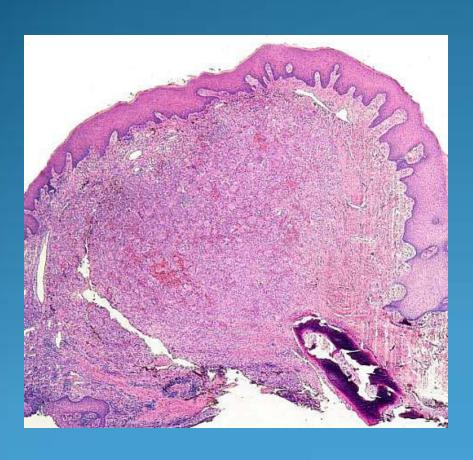

- This is a giant cell tumor of tendon sheath but with oral mucosa-look for this surface!
- Numerous giant cells with spindled stroma
- May have hemorrhage or bone